अ० मा० आ० सं० अस्पताल / A.I.I.M.S. HOSPITAL
बहिरंग रोगी विभाग / Out Patient Department

अस्पताल में जलाने पर प्रतिबन्ध है। / SMOKING IS PROHIBITED IN HOSPITAL PREMISES



एकक / Unit _____

OPR-6

बाल चिकित्सा विभाग
UHID: 108573783
Dept No: 20250030028735

कक्षा / Room: C-211
Queue / संख्या: N3
Unit: POC

वय / Age	_____
_____ / Address	_____

उपनाम / ARIAN
ARYAN
S/O CHANDER DEV
3Y 2M 18D / Male (♂)
GUTHANI DIST SIWAN BIHAR, INDIA



नया पेश / New Patient
General Rs 0

दिनांक / Date

3
10-6/25

उपचार / Treatment
(R) EDRB:

Received cycle-1 HdCEV : 1/11 and 2/11.
No acute concerns.

- * Baseline MRI - RC discussion ✓
- * PET - Still pending - 24/11/25 - To EXPEDITE
- * BM and CSF reports - To COLLECT

2nd cycle chemo: dated 24/11 and 25/11.

Poc file date : 1/12/25

Advice:

R/w on 22/11/25 E CBC / RFT / UFT. To check
post chemo labs and start cycle-2.



एसा का पहला संकेत, स्वच्छता से कैंसर को रोकना / CLEAN AND GREEN AIIMS
अंगदान जीवन का बहुमूल्य उपहार / ORGAN DONATION - A GIFT OF LIFE
O.R.B.O., AIIMS, 26588360, 26593444, www.orbo.org Helpline - 1080 (24 hrs service)





Unit _____

OPR-6

विक्रमसिंहा विभाग
 UHID: 108573783
 Dept No: 20250030028735

कमरा / Room C-211
 Queue / संख्या N3
 Unit-I: POC

संशोधित पंजीकृत सं० / O.P.D. Regn. No. _____	
आयु / Age	पता / Address

डॉ. अक्षय कुमार
 CHANDER DEV
 M 18D / M(989)
 HANI DIST SIWAN BIHAR, INDIA

Barcode
 Reporting: 02.31.05
 17/11/2025

Patient General Rs. 0

Date
 3
 0-6/11

उपचार / Treatment
(R) EORP :

Received cycle-1 HdCEV : 1/11 and 2/11.
 No acute concerns.

- * Baseline MRI - RC discussion ✓
- * PET - Still pending - 27/11/25 - To EXPEDITE
- * BM and CSF reports - To COLLECT

2nd cycle chemo: dated 24/11 and 25/11.

Poc file date : 1/12/25

Advice:

R/w on 22/11/25 E CBC / RFT / UFT. To check

Pre chemo labs and chart cycle-2.

एम्स का यहाँ सकल, स्वच्छता से काया कल्य / CLEAN AND GREEN AIIMS

अंगदान-जीवन का बहुमूल्य उपहार / ORGAN DONATION - A GIFT OF LIFE

O.R.B.O., AIIMS, 26588360, 26593444, www.orbo.org Helpline - 1060 (24 hrs service)

मेरा अस्पताल
 My Hospital
 meraaspatal.nhp.gov.in
 Jangma
 KR

ब. रो. वि. कार्ड

हॉस्पिटल

अनुभाग व दिन
Collection and Day VI
बुधवार व शनिवार
Wednesday & Saturday

कब्रता नंबर
Cabin No.

QR Code



QR Code

Group /
ग्रेड

N3

Unit /
यूनिट



Reporting: 02 25 25
17/03/2025

टंडन का एकक
Tandon's Unit

Name of the Patient

S/D/W

Sex

आयु
Age

पता
Address

दिनांक
DATE

निदान
DIAGNOSIS

उपचार Treatment

1/9/25

C/S/B SR-Radio in NRE units

- B/L RD
- (LE) - mass +nt occupying 20% of globe.
- (RE) - mass +nt occupying 10% of globe.
- ON - WNL
- No obvious reading
- No scleral / extraocular involvement
- Review in AB clinic (142) at [unclear]

कृपया इस कार्ड को सुरक्षित रखें तथा अनुपस्थान में दिखाने से सभ्य हर वक्त साथ-साथ।
Kindly keep this Card safely and bring it on your follow-up visits.

1. धूम्रपान नियोध 2. कूड़ा कर्बट कोषण कूड़ेदान में ही डालें 3. बुखिदे नहीं
1. No Smoking 2. Use Dustbin 3. No Spitting

Handwritten notes at the top of the page, including "Handwritten" and "25 mg" with some illegible text.

- ② etc reports
- ③ expansion - Form 1050

~~Handwritten scribbles~~

Progress R
22/11/23
SPM

100 @ EORAB / 100% H DCEV /
② eye discharge / chemosis
③ lower eye lid swelling

- No fever.
- No other cough.
- No cough.

OIF - active alert

pH = 7.32

Ubl: 82, $\frac{3970}{2960}$ (4.9)

Plan ①. RPE to SR review.

- x day ② Levofloxacin (457 mg 13ml) 5ml - 5ml BD.
- ③ Tax Pentop (20 mg 1ml) 1/2 tab OD
- ④ CPR

8/1/24 - 9:15 AM oncology clinic

(R) Enucleated

(C) group ERB ERD as 059

↓

NRC: MRI to be repeated
to note regression

Repeat MRI not done.

Adw

† CEMRI Fat suppressed

2mm size thymic on spinal
gang

Axial (around right)

✓
Thursday (53) 10 AM

A

10/10/25

EUA ↓ UG done ↓ ward admission
(bed 122)
(Prof Bhawana / Dr Sumit / Dr Loni / Dr Naintara)

Δ: BE Cataract E Gyp E Rb T RD.

VER < / NSRS BE

USG BE AL < 21 mm
19.7 mm

(27) (9/10/25) BE mass, lesion giving moderate to high spikes prob. Rb.

A memb. in LE persistent till 70dB likely Rb⊕.

NRC (1/9/25): B/L RD LE mass⊕ occupying 20% of globe
RE mass⊕ occupying 10% of globe

ON: WNL

No obvious seeding

No scleral/extrascleral involvement

Genetic test (16/6/25): Rb1⊕, AD, heterozygous

EUA (10/10/25)

BE AS: no NVI, no extrusion uveae
BE intumescent cataract,
fundus details NOT visible.

USG: RE mass filling almost 50% of vitreous cavity T calcification

LE mass ↓ size noted as compared to previous scan. Rb⊕.

UBM: BE intumescent cataract; no lens touch.

NRC review on Monday (13/10/25) @ 10am (53)

f/b plan for RE enucleation. J

NRC (13/10/25) :

no significant change in LE globe compared to previous scans ~ stable size of mass

RE mass occupying >50% of globe.

mass size: RE > LE

BE no scleral breach

ON: BE WNL

BE RD ⊕.

Ocular Prosthesis:

NBC discussion (25/11/24)

- ② Regression noted. Extent of Regression couldn't be assessed
Optic Nerve involvement couldn't be commented
SCAN inadequate.

Low Vision Trial:

Adv: CEMRI (orbit) (to be repeated)
why no brain.

Review with fresh scans in RB clinic (142) Mon/Wed 2pm.

g

24/11/24
1653
② 1156

AP: 5.61

ASD: 7.06

RD ⊕

Reship v ⊕

↓
RVA 1 week (142) and RB

21/1/2026
R No 143
at 11 AM,

clini ↓

vs BUA done 2 units 4 2 more Ref. Blaine hands /
 Dr Louis / Dr Deep / Dr Anant /
 Dr Laksh

Date:

ASOCT

4/1/20 (R/O) Gonioscopy (for 4PE) - 20/10/20
 ↓
 (42) 4PE RB. c RD.
 (60) HDCEV (last 8 months) HPE: none
 (R) OKT 5/8/25

PSOCT/OCTA

(142B)

Report NVI + ID SI

FAF/FFA

A/S OD:
 annular - clear
 Ac - shallow/megala.
 tortuosity
 characteristics

NVI (+)



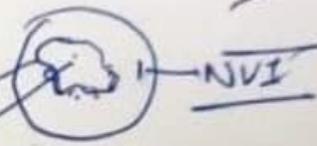

ICGA

AS



USG

Apical Height
 Basal Diameter

new
 3mm

USG 42 = RD c: elo apical changes
 in retina

Ultrasonography - Tue 5/3 10:00am

c: tortuosity lesion AT = 6.14
 HD = 845.

Adv - old myopia 3/15 x 42 x 52.